

Pediatric Supraventricular Tachycardia



History

- SAMPLE
- Medications or Toxic Ingestion (Aminophylline, Diet pills, Thyroid supplements, Decongestants, Digoxin)
- Drugs (nicotine, cocaine)
- Congenital Heart Disease
- Respiratory Distress
- Syncope or Near Syncope

Signs and Symptoms

- Heart Rate: Child > 180/bpm
 Infant > 220/bpm
- Pale or Cyanosis
- Diaphoresis
- Tachypnea
- Vomiting
- Hypotension
- Altered Level of Consciousness
- Pulmonary Congestion
- Syncope

Differential

- Heart disease (Congenital)
- Hypo / Hyperthermia
- Hypovolemia or Anemia
- Electrolyte imbalance
- Anxiety / Pain / Emotional stress
- Fever / Infection / Sepsis
- Hypoxia / Hypoglycemia
- Medication / Toxin / Drugs (see HX)
- Pulmonary embolus
- Trauma / Tension Pneumothorax

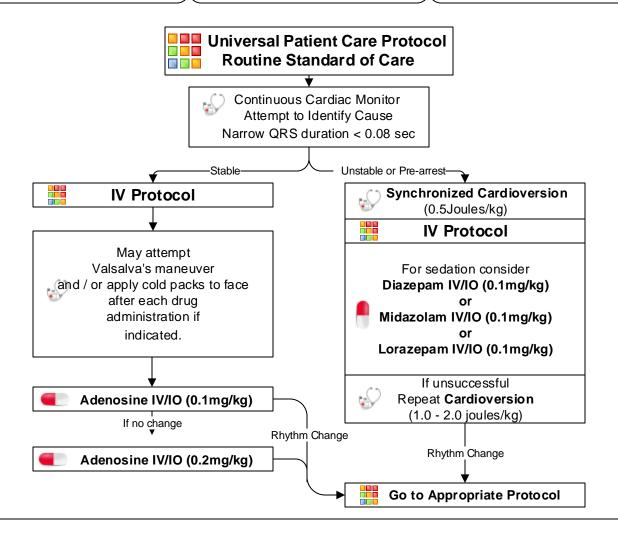

Pearls

- Recommended Exam: Mental Status, Skin, Neck, Lung, Heart, Abdomen, Back, Extremities, Neuro
- Carefully evaluate the rhythm to distinguish Sinus Tachycardia, Supraventricular Tachycardia, and Ventricular Tachycardia
- Separating the child from the caregiver may worsen the child's clinical condition.
- Pediatric pads should be used in children < 10 kg or Broselow-Luten color Purple
- Monitor for respiratory depression and hypotension associated if Diazepam or Midazolam is used.
- Continuous pulse oximetry is required for all SVT Patients if available.
- Document all rhythm changes with monitor strips and obtain monitor strips with each therapeutic intervention.
- As a rule of thumb, the maximum sinus tachycardia rate is 220 the patient's age in years.